## (Open Access)

# Pathological changes in liver morphology of Crucian carp (*Carassius*) from Seferani Lake in Dumrea region

ELDORES SULA<sup>1\*</sup>, VALBONA ALIKO<sup>2</sup>

<sup>1\*</sup>Department of Nurse and Physiotherapy, Aldent University, Tirana, Albania

2Department of Biology, Faculty of Natural Sciences, Tirana, Albania

\* Corresponding author E-mail: eldoressula@info.al

#### Abstract

The present study was conducted to determine the effect of stress in liver of *Carassius carassius*, a freshwater fish that normally dwell in the bottom layer of the waters of lakes, rivers and reservoirs. It is a sedentary fish that naturally feeds on zoo benthos and plant components and thanks to its sensitivity to the changes in surrounding medium is an ideal animal for indication of the health of freshwater aquatic ecosystems. It is susceptible for the teleost fish liver to be disturbed by numerous, stressful factors that influence in their health. Liver pieces of 30 individuals collected from Seferani Lake, in Dumrea region (Elbasan, Albania), were excised and processed for standard histopathological analysis. The result revealed pathological changes in liver tissue including heterogeneity of tissue parenchyma, irregular hepatocyte cells and their nuclei. Massive vacuolization of liver cells and their nuclei, necrotic foci, karyolysis and karyopicnosis were also observed. Our findings imply that histopathological evaluation can be used effectively as biomarker of fish physiological stress response and health status.

Key words: histopathology, liver, necrosis, physiological stress response, fish health.

#### 1. Introduction

The environment is continuously loaded with foreign organic chemicals released by urban communities and industries [19]. Agricultural, industrial and domestic effluents generally contain a wide variety of organic and inorganic pollutants, such as solvents, oils, heavy metals, pesticides, fertilizers and suspended solids [13] invariably, are discharged into lakes, rivers and streams, without proper treatment. Nowadays more frequently many thousands of organic trace pollutants, such as polychlorinated biphenyls (PCBs), organochlorine pesticides (OCPs), polycyclic aromatic hydrocarbons (PAHs), polychlorinated dibenzofurans (PCDFs) and dibenzop-dioxins (PCDDs) have been produced and, in part, released into the environment becoming potential risks for aquatic ecosystems [19]. Such contaminants change water quality and may cause many problems to fish, such as diseases and structural alterations [3]. Fish liver appears as does the liver of other vertebrates as a key organ which controls many life function and plays a vital role in fish physiology,

both in anabolism (proteins, lipids and carbohydrates) and catabolism (nitrogen, glycogenolysis detoxification) and acts as storage center for many substances, mainly glycogen [20, 1]. Fish liver is an important model for the study of interaction between environmental factors and hepatic structures and functions [22, 10]. Histopathological changes have been widely used as biomarkers in the evaluation of the health of fish exposed to stress factors [24]. One of the great advantages of using histopathological biomarkers in environmental monitoring is that this category of biomarkers allows examining specific target organs, especially liver, that is responsible for vital functions, such as excretion, accumulation and biotransformation of xenobiotics in the fish [5]. Furthermore, the alterations found serve as warning signs of damage to animal health [7]. Histopathological biomarkers are closely related to other biomarkers of stress since many pollutants have to undergo metabolic activation in order to be able to provoke cellular change in the affected organism. For example, the mechanism of action of several xenobiotics could initiate the formation of a specific

enzyme that causes changes in metabolism, further leading to cellular intoxication and death, at a cellular level, whereas this manifests as necrosis, i. e. histopathological biomarker on a tissue level. As well as from chemical insult, histopathological lesions may arise from infectious diseases and parasites, provoking necrotic and degenerative alterations to which the organism responds with an inflammatory, defensive reaction [23, 17]. The Dumrea region is a very important area from the biological and economical point of view. Belshi, Merhoja and Seferani Lakes are the most important between 80 carstic lakes which are situated in this plateau. The number of inhabitants in the surrounding areas of these lakes has increased in the last 20 years. These processes are followed by damages caused to the vegetation around the lakes, the discharge of many different kinds of organic and inorganic pollutants into the lakes including some organic fish food [9]. The aim of the present investigations was to perform a histological analysis in liver tissue of Carassius carassius, exposed in different stress factors.

## 2. Material and Methods

**2.1.** Sample collection: Thirty live adult fish, *Carassius carassius* (total body length 15-22 cm) were collected from Seferani Lake at Dumrea region, Belsh. Fishes were used without sexual distinctions, after their identification, the body cavity were opened through a midventral incision and the liver was immediately fixed in formaldehyde solution.

**2.2** Light Microscopy: After fixation, samples of liver were dehydrated in an ethanol series, cleared in xylene and embedded in paraffin wax and sectioned at  $5\mu$ m. After dewaxing with xylene and hydration in ethanol series of descending concentration, sections were stained for general histological purposes with haematoxylin and eosin stain. At the end the evaluation of quality and amount of hepatic tissue is

done for every sample such as transparency of the tissue, the vitality of the cells and the ratio of nucleus and citoplasmatic diameters.

### 3. Results and Discussion

#### Histopathological evaluation

Table 1 contain data of the characteristics of cells in liver tissues of fishes used in the experiment. Characteristics such as tissue density, transparency, cell vitality, nucleoplasmic ratio etc.

Tissue Transparency (T.T) and Cell Membrane (C.M) are expressed with number from 0-3 and 0-1 respectively:

0 –solid tissue	0-continued membrane
1-easily transparent	1-interrupted membrane
2-middle transparent	
3-very transparent	

Using the data collected we built the dependency of tissue transparency, percentage of vital cells as well as nucleoplasmic ratio to tissue density.

Observing these dependencies we come to the conclusion that when the density increases the transparency of the tissue is higher, which means the damage is bigger (Fig. 1). Whereas the dependency of vital cells to the density becomes smaller (Fig. 2).

The ratio created between Nucleoplasmic Ratio and Density shows us that, when the density decreases the ratio becomes <sup>1</sup>/<sub>2</sub> which means citoplasm is the double of the nucleus (Fig 3).

By microscopic observations we notice other characteristics which tell us about the damage of tissue liver. These damages include heterogenous parenchyma of tissues and vacuolisation is also noticed (Fig. 4), non-regular forms of hepatocytes and their nucleus, as well as massive necrotic ingles (Fig. 5), nuclear degeneration karyolysis and karyopyknosis is also observed (Fig. 6).

Fish	L.W	L.V	T.D	T.T	C.M	V.C	N.D	C.D	NP.R
Nr.	g	ml	$g/cm^3$			%	$\mu m$	$\mu m$	
1	2	4	0.5	1	0-1	55	45.3	162.4	0.28
2	3	5.4	0.6	0	0	95	77.4	156.8	0.49
3	4	3.3	1.2	3	1	25	32.6	196.5	0.17
4	1.7	3.5	0.5	1	0-1	65	65.7	136.4	0.48
5	3	6	0.5	1	0	80	64.5	146.7	0.44
6	2.4	7.8	0.3	0	0	98	59.7	184.6	0.32
7	3.3	4.8	0.7	2	1	35	38.5	176.3	0.22
8	3	3	1.0	3	1	30	34.3	188.4	0.18
9	5.2	7.5	0.7	2	0-1	60	40.4	145.8	0.28
10	3.4	4.6	0.7	2	1	40	36.9	188.4	0.20
11	4	4.5	0.9	3	1	20	32.3	193.6	0.17
12	2	4.7	0.4	1	0	85	76.5	187.8	0.41
13	3	7	0.4	0	0	90	65.8	124.8	0.53
14	4.1	5	0.8	3	1	35	34.7	175.8	0.20
15	2.6	6.3	0.4	1	0	75	67.8	127.5	0.53
16	4.4	8	0.6	2	0	55	58.4	164.8	0.35
17	3.6	5.6	0.6	1	0-1	35	42.4	128.5	0.33
18	4	3.7	1.1	3	1	30	39.5	183.7	0.22
19	3	5.4	0.6	1	0-1	45	56.9	137.9	0.41
20	2.5	4.8	0.5	2	0	50	64.8	153.2	0.42
21	1.8	3.6	0.5	2	0-1	45	44.5	173.9	0.26
22	4.2	7	0.6	1	1	35	37.6	173.5	0.22
23	3	6.2	0.5	2	0	65	53.5	158.3	0.34
24	4	7	0.6	2	1	50	54.3	185.3	0.29
25	5	6.7	0.7	3	1	35	47.2	191.7	0.25
26	3.6	5.8	0.6	1	0-1	80	68.4	136.5	0.50
27	2.8	4	0.7	2	1	45	45.9	168.3	0.27
28	2.4	3.6	0.7	2	1	50	40.5	143.6	0.28
29	3	6	0.5	0	0-1	65	56.4	137.5	0.41
30	3.1	5.9	0.5	1	0	80	72.5	187.1	0.39

**Table 1.** L.W liver weight, L.V liver volume, T.D tissue density, T.T tissue transparency, C.M cell membraneV.C vital cells, N.D nucleus diameter, C.D cytoplasm diameter, NP.R nucleoplasmic ratio

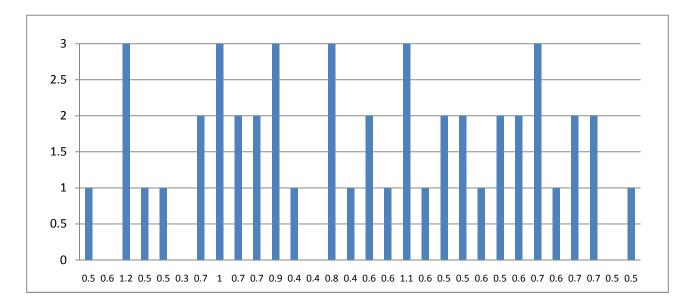

Figure 1. Dependency between tissue transparency T.T and tissue density T.D

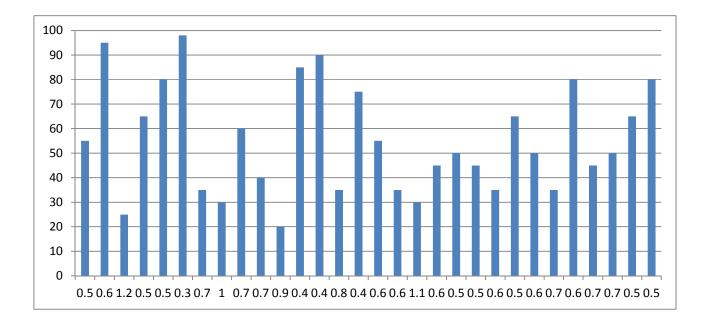

Figure 2. Dependency between vital cells V.C and tissue density T.D

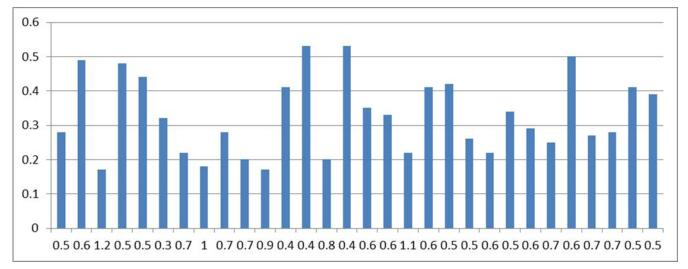

Figure 3. Dependency between nucleoplasmic ratio NP.R and tissue density T.D

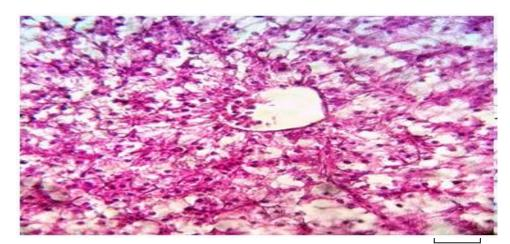

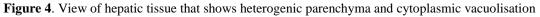

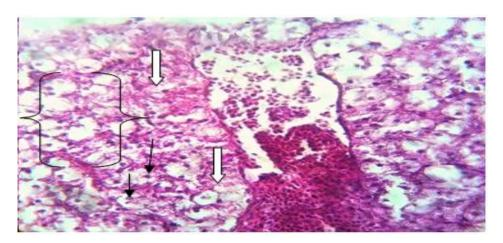

**Figure 5.** Cellular and nuclear polymorphism. White arrows show a change of the shape of cells. Black arrows show a reduction of the nuclei. Brackets show cellular necrotic ingles.

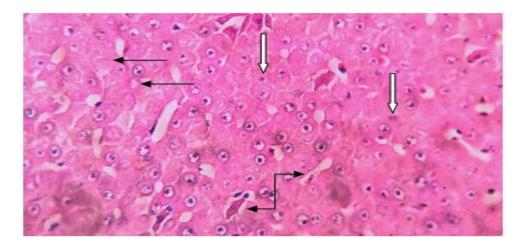

**Figure 6**. Nuclear degeneration and sinusoidal capillaries. Arrows show nuclear degeneration, black arrows show karyopysis, white arrows show karyopyknosis, elbow double-arrow show sinusoidal capillaries.

The organ associated most with the detoxification and biotransformation process is the liver, and due to its function, position and blood supply [21] it is also one of the organs most affected by contaminants in the water [16]. Anomalies such as irregular shaped hepatocytes, cytoplasmic vacuolation and nucleus in a lateral position, close to the cell membrane, were also described [4]. Vacuoles in the cytoplasm of the hepatocytes can contain lipids and glycogen, which are related to the normal metabolic function of the liver. Depletion of the glycogen in the hepatocytes is usually found in stressed animals [7, 25], because the glycogen acts as a reserve of glucose to supply the higher energetic demand occurring in such situations [14]. [12] described increased vacuolisation of the hepatocytes as a signal of

degenerative process that suggests metabolic damage, possibly related to exposure to contaminated water. Change in the diameters of the nuclei of hepatocytes can be considered a response to a stressor, and is indicative of activation of liver function as a result of increased metabolic activity against adverse conditions [8, 18, 2]. On the other hand, a decrease in the size of the nuclei can be related to the possible multiplication of hepatocytes during the replacement of damaged cells [6]. This type of change is indicative of the cell degeneration process, since it starts with the condensation and reduction of the diameter of nuclei (pyknosis), suggesting an early apoptosis event [11, 15]. An increased number of sinusoids can be signs of stress in fish, which may be caused by the presence of chemical agents [12, 26].

# 4. Conclusions

The histological changes observed in the liver of the fish, Carassius carassius in the present study indicate that the fish were responding to the direct effects of the stress factors. The analysis variation in the histological parameters confirms that histopathological alterations are good biomarkers for field assessment, in particular in urban lake areas that are naturally subject to a multiplicity of environmental variations. It must be emphasized that histopathology is able to evaluate the early effects and the responses to acute exposure to chemical stressors. In conclusion the present study showed that histopathology is a useful biomarker for environmental contamination. The liver showed to be the organ most affected by the type of stressors to which the fish were subjected. The teleost fish species, C. carassius, was shown to be appropriate for in situ tests and environmental monitoring.

# 5. References

- Akiyoshi H, Inoue A: Comparative histological study of teleost livers in relation to phylogeny. Zool. Sci. 2004, 21(8): 841-850.
- Benze TP, Sakuragui MM, de Paula Zago LH, Fernandes MN: Subchronic exposure to diflubenzuron causes health disorders in neotropical freshwater fish, *Prochilodus lineatus*. Environ Toxicol 2014, 31(5): 533-542.
- 3. Chang S, Zdanowicz VS, Murchelano RA: Associations between liver lesions in winter flounder (*Pleuronectes americanus*) and sediment chemical contaminants from north-east United States estuaries. Journal of Marine Sciences 1998, 55: 954-969.
- Fanta E, Rios FS, Romão S, Vianna ACC, Freiberger S: Histopathology of the fish *Corydoras paleatus* contaminated with sublethal levels of organophosphorus in water and food. Ecotoxicology and Environmental Safety 2003, 54(2): 119-130.

- 5. Gernhofer M, Pawet M, Schramm M, Müller E, Triebskorn R: Ultrastructural biomarkers as tools to characterize the health status of fish in contaminated streams. Journal of Aquatic Ecossystem, Stress and Recovery 2001, 8(3): 241-260.
- Gul S, Belge-Kurutas E, Yildiz E, Sahan A, Doran F: Pollution correlated modifications of liver antioxidant systems and histopathology of fish (*Cyprinidae*) living in Seyhan Dam Lake, Turkey. Environ Int 2004, 30(5): 605–609.
- 7. Hinton DE, Laurén DJ: Liver structural alterations accompanying chronic toxicity in fishes: potentional biomarkers of exposure. Biomarkers of Environmental Contamination. Boca Raton, Lewis Publishers; 1990: 51-56.
- Langiano Vdo C, Martinez CB: Toxicity and effects of a glyphosate-based herbicide on the Neotropical fish *Prochilodus lineatus*. Comp Biochem Physiol C Toxicol Pharmacol 2008, 147(2): 222–231.
- 9. Mali S, and Shumka S: The Coliform pollution levels in Belshi, Merhoja and Seferani lakes as an expression of different human activity on them. International conference on carstic water bodies in Albania 2010, 162-167.
- Morina V, Aliko V, Eldores S, Gavazaj F, Kastrati Dh, Cakaj F,: Histopathologic Biomarker of Fish Liver as Good Bioindicator of Water Pollution in Sitnica River, Kosovo. The Global Journal of Science Frontier Research Agriculture and Veterinary 2013, 13(5): 0975-5896.
- 11. Nowak BF, Kingsford MJ: Exposure to ThiodanVR results in lipofuscin accumulation in hepatocytes of the freshwater catfish *Tandanus tandanus*. Dis Aquat Organ 2003, **56**:135–143.
- 12. Pacheco M, Santos MA: Biotransformation, genotoxic and histopathological effects of environmental contaminants in European eel (Anguilla anguilla L.).

Ecotoxicology and Environmental Safety 2002, **53**(3): 331-347.

- 13. Pandey S, Parvez S, Sayeed I, Haque R, Bin-Hafeez B, Raisuddin S: Biomarkers of oxidative stress: a comparative study of river Yamuna fish Wallago att (Bl. & Schn.). Science of the total environment 2003, 309(1-3): 105-115.
- 14. Panepucci RA, Panepucci L, Fernandes MN, Sanchez JR, Rantin V: The effect of hypoxia and recuperation on carbohydrate metabolism in pacu (*Piaractus mesopotamicus*). Brazilian Journal of Biology 2001, 61: 547-554.
- 15. Rabitto IS, Alves Costa JR, Silva de Assis HC, Pelletier EE, Akaishi FM, Anjos A, Randi MA, Oliveira Ribeiro CA: Effects of dietary Pb(II) and tributyltin on neotropical fish, *Hoplias malabaricus*: histopathological and biochemical findings. Ecotoxicol Environ Saf 2005, 60(2): 147–156.
- 16. Rodrigues EL, Fanta E: Liver histopathology of the fish *Brachydanio rerio* after acute exposure to sublethal levels of the organophosphate Dimetoato 500. Revista Brasileira de Zoologia 1998, 15: 441-450.
- 17. Roganovic-Zafirova D, Jordanova M, Panov S, Velkova-Jordanoska L: Hepatic capillariasis in the Mediterranean barbell (*Barbus meridionalis petenyi* Heck.) from Lake Ohrid. Folia Veterinaria 2003, 47(1), 35–37.
- 18. Sarma K, Pal AK, Sahu NP, Dalvi RS, Chatterjee N, Mukherjee SC, Baruah K: Acute and chronic effects of endosulfan on the haemato-immunological and histopathological responses of a threatened freshwater fish, spotted murrel, *Channa punctatus*. Fish Physiol Biochem 2012, 38(2): 499–509.
- 19. Stegeman JJ, Hahn ME: Biochemistry and molecular biology of monooxygenase: current perspective on forms, functions, and regulation of cytochrome P450 in aquatic species. In: Malins, D.C.,Ostrander, G.K. (Eds.), Aquatic toxicology; Molecular, Biochemical and Cellular Perspectives.

Lewis Publishers, CRC press, Boca Raton 1994, 87-206.

- 20. Takashima F, Hibiya T: **An atlas of fish histology: normal and pathological features**: 2<sup>nd</sup> edn: 1995.
- 21. Van der Oost R, Beber J, Vermeulen NPE: Fish bioaccumulation and biomarkers in environmental risk assessment: a review. Environmental Toxicology and Pharmacology 2003, 13(2): 57-149.
- Velkova-Jordanoska L, Kotoski G: Histopathological analysis of liver in fish (*Barbus meridionalis*) in reservoir trebenita. Nat. Croat 2005, 14(2): 147-153.
- 23. Velkova-Jordanoska, L.: Histopatological and molecular-diagnostical study of the hepatic capillary in black barbel (Barbus meridionalis petenyi Heck.) in Lake Ohrid. MSc Thesis, Univ. St. Cyril and Methodius, Skopje, R. Macedonia. 2002.
- 24. Wester PW, Canton JH: **The usefulness** of histopathology in aquatic toxicity studies. Comparative Biochemistry and Physiology 1991, **100**(1-2): 115-117.
- 25. Wilhelm Filho D, Torres MA, Tribess TB, Pedrosa RC, Soares CHL: Influence of season and pollution on the antioxidant defenses of the cichlid fish acará (*Geophagus brasiliensis*). Brazilian Journal of Medical Biology and Research 2001, 34(6): 719-726.
- 26. Wolf JC, Baumgartner WA, Blazer VS, Camus AC, Engelhardt JA, Fournie JW, Frasca S, Jr., Groman DB, Kent ML, Khoo LH, Law JM, Lombardini ED, Ruehl-Fehlert C, Segner HE, Smith SA, Spitsbergen JM, Weber K, Wolfe MJ: Nonlesions, misdiagnoses, missed diagnoses, and other interpretive challenges fish histopathology in studies: a guide for investigators, authors, reviewers, and readers. Toxicol Pathol 2015, 43(3): 297-325.